

FIG. 4

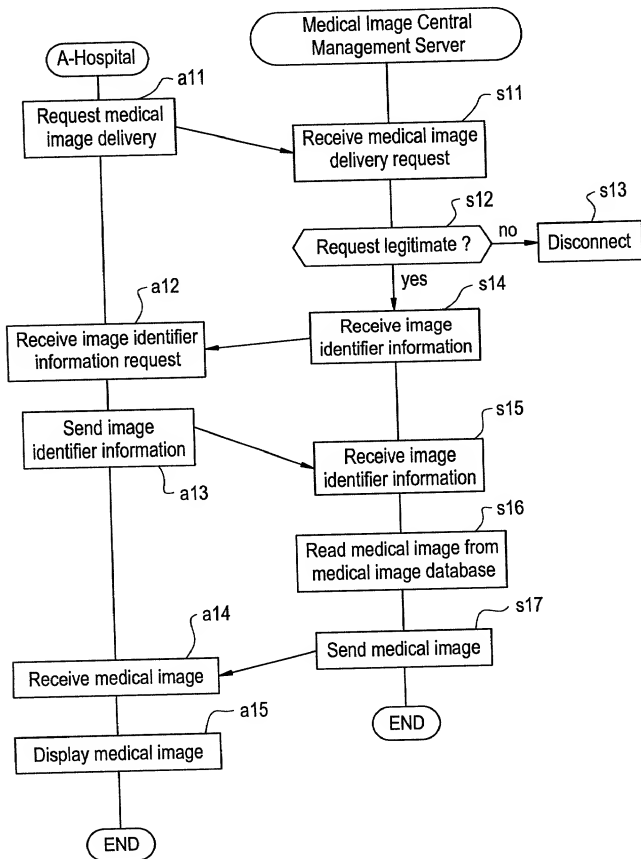

FIG. 5

G1




Patient ID		A 1 2 3 4 5		Patient Name:		Tokkyo, Taro	
Delivery Specification	Imaging Date	Image Type	Apparatus ID	Site	Comment	Thumbnail	
<input type="checkbox"/>	2000-3-23 10:35	M R image	A_MRI#2	Heart	Cardiomyopathy suspected		
<input checked="" type="checkbox"/>	2000-3-23 11:47	M R image	A_MRI#1	Lung	Lung cancer suspected		
<input type="checkbox"/>	2000-3-28 13:21	C T image	A_CT#1	Liver	Normal		
<input type="checkbox"/>	2000-3-28 10:38	X-ray image	A_X#1	Liver	Normal		
<input type="checkbox"/>	2000-5-16 15:16	C T image	A_CT#1	Pan- creas	Acute pancrea- titis suspected		

FIG. 6

